(when to initiate therapy with an agent, at what dose, duration, etc.).<sup>2</sup> Changing biologic therapy works in some cases.<sup>4</sup>

We report the case of a patient with idiopathic uveitis, papillitis, and EMQ, who after 1 year of treatment with prednisone, cyclosporine, azathioprine, and infliximab had no improvement and underwent a change in anti-TNF- $\alpha$  treatment to adalimumab, achieving a major clinical response within 2 months.

In July 2009, a 58-year-old male came to the office complaining of pain in the right eye. Ophthalmologic examination showed Tyndall sign (+), vitritis (++), papillitis with periphlebitis around the papilla, and cystoid emerging macular edema (CME) with visual acuity (VA) of 0.5. The anamnesis for connective tissue disease and spondyloarthritis was negative and the analytical studies had not relevant findings, with negative HLA-B27. The first treatment was transeptal infiltration with triamcinolone acetonide, cyclosporine (5 mg/kg/day), and prednisone (60 mg/day). In August the patient presented a respiratory infection that required hospitalization, so we discontinued cyclosporine and prednisone was reduced (30 mg/day).

In January 2010 the treatment was changed to azathioprine (100 mg/day), prednisone (40 mg/day), and infliximab (5 mg/kg/day, weeks 0, 2, 6, and then every 8 weeks). No improvement was seen and by April 2010 treatment with infliximab was reduced to a dose every 4 weeks, and azathioprine was increased to 150 mg/day.

In August 2010, the patient still had pain, papillitis, and EMQ (Fig. 1A) and 0.2 of VA, so we switched the anti-TNF- $\alpha$  to adalimumab (40 mg/s every 2 weeks) maintaining azathioprine. After a month with this treatment the VA improved to 0.4 and the pain disappeared. At 2 months, papillitis decreased (Fig. 1B), and AV reached 0.5. In December 2010 the patient remained stable (Fig. 1C) with adalimumab treatment and azathioprine (100 mg/day).

There is some evidence that not all anti-TNF- $\alpha$  have the same efficacy in the treatment of uveítis. Etanercept (a p75 TNF- $\alpha$  receptor and human IgG Fc fusion protein) has demonstrated efficacy in treating uveítis<sup>2,3,5</sup>; however, infliximab (chimeric monoclonal antibody) and adalimumab (monoclonal human antibody) may be effective in the treatment of refractary<sup>2-9</sup> uveitis. There is no comparative data to support the superiority of one antibody over the other, and influencing this choice we find, among others, the route of administration and patient<sup>10</sup> preference. In case of an

absence of response to anti-TNF, which can be seen, among others, with infliximab due to antichimeric antibodies, switching to a second anti-TNF antibody may be effective as has been observed in other inflammatory diseases.

This case shows that adalimumab is an effective drug in the treatment of uveitis refractory to conventional treatment, even in cases that did not respond to other anti-TNF- $\alpha$ . Therefore, the first choice of anti-TNF- $\alpha$  did not produce satisfactory effects after a few months, and the best option was to change the anti-TNF- $\alpha$ .

## References

- 1. Lin J, Ziring D, Desai S, Kim S, Wong M, Korin Y, et al. TNFa blockade in human diseases: an overview of efficacy and safety. Clin Immunol. 2008;126:13–30.
- Imrie FR, Dick AD. Biologics in the treatment of uveitis. Curr Opin Ophthalmol. 2007:18:481–6.
- 3. Biester S, Deuter C, Michels H, Haefner R, Kuemmerle-Deschner J, Doycheva D, et al. Adalimumab in the therapy of uveitis in childhood. Br J Ophthalmol. 2007:91:319–24.
- Dhingra N, Morgan J, Dick AD. Switching biologic agents for uveitis. Eye. 2009;23:1868–70.
- Lim L, Suhler EB, Smith JR. Biologic therapies for inflammatory eye disease. Clin Experiment Ophthalmol. 2006;34:365–74.
- Sobrin L, Kim EC, Christen W, Papadaki T, Letko E, Foster CS. Infliximab therapy for the treatment of refractory ocular inflammatory disease. Arch Ophthalmol. 2007;125:895–900.
- Mushtaq B, Saeed T, Situnayake RD, Murray PI. Adalimumab for sighthreatening uveitis in Behcet's disease. Eye. 2007;21:824–5.
- Takase K, Ohno S, Ideguchi H, Uchio E, Takeno M, Ishigatsubo Y. Succesful switching to adalimumab in an infliximab-allergic patient with severe Behçet disease-related uveitis. Rheumatol Int. 2011;31:234–45.
- Diaz-Llopis M, García-Delpech S, Salom D, Udaondo P, Hernandez-Garfella M, Bosch-Morell F, et al. Adalimumab therapy for refractory uveitis: a pilot study. J Ocul Pharmacol Ther. 2008;24:351–61.
- Valesini G, Iannuccelli C, Marocchi E, Pascoli L, Scalzi V, Di Franco M. Biological and clinical effects of anti-TFNalpha treatment. Autoimmun Rev. 2007;7: 35–41.

Senen González-Suárez, <sup>a,\*</sup> Edilia Garcia-Fernandez, <sup>a</sup> Roberto Martinez-Rodriguez, <sup>b</sup> Rita de la Cruz-Kuhnel, <sup>b</sup> Carmen Ordás-Calvo<sup>a</sup>

<sup>a</sup> Servicio de Reumatología, Hospital de Cabueñes, Gijón, Spain <sup>b</sup> Servicio de Oftalmología, Hospital de Cabueñes, Gijón, Spain

E-mail address: sgonzalezs6@yahoo.es (S. González-Suárez).

Development of Pylomatrixoma After the Subcutaneous Injection of Methotrexate for the Treatment of Juvenile Idiopathic Arthritis\*

Desarrollo de pilomatrixoma tras la inyección subcutánea de metotrexato en el tratamiento de la artritis idiopática juvenil

To the Editor,

Pilomatrixoma (PM), pilomatricoma or calcifying Malherbe's epithelioma are benign skin tumors derived from the hair follicles. They usually occur in children and adolescents as a single tumor in the upper body and their etiology is unknown. In this regard, it has been described in association with multiple trauma and disease, with no clear causal relationship. We report the

first case of a child diagnosed with juvenile idiopathic arthritis (JIA) who developed a PM in the puncture site of subcutaneous methotrexate administration and we review the literature in this regard.

The patient, a girl, was diagnosed in 2007 with JIA at 3 years of age due to the presence of idiopathic chronic monoarthritis and with her father presenting Psoriasis. She had been treated with local infiltration of corticosteroids on 2 occasions and then, due to the persistence of disease activity, was prescribed weekly subcutaneous methotrexate in 2008. Currently, the patient is 7 years old and is on weekly subcutaneous methotrexate (15 mg/0.3 ml), being clinically asymptomatic and performing a normal life. After the last administration of subcutaneous methotrexate she presented a nodular cystic lesion. The lesion was treated with local cold, without improvement. Subsequently, it increased in size and consistency, becoming harder and painful upon palpation. On examination she had a hard, subcutaneous injury and uneven surface on the lateral aspect of the left arm, about 2 cm in diameter, painful on palpation, not adhered to deep planes and covered with purplish skin. We conducted a consultation

<sup>\*</sup> Corresponding author.

<sup>†</sup> Please cite this article as: Afonso Pérez E, et al. Desarrollo de pilomatrixoma tras la inyección subcutánea de metotrexato en el tratamiento de la artritis idiopática juvenil. Reumatol Clin. 2012. http://dx.doi.org/10.1016/j.reuma.2012.05.009

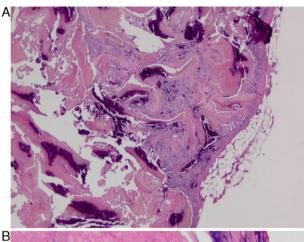

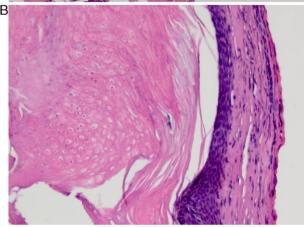

**Fig. 1.** (A) A well-defined, non-encapsulated tumor of the hair matrix. Cell proliferation in the lobes distinguished aspect formed by basaloid cells, keratinization and dystrophic calcifications (hematoxylin–eosin). (B) Under more detail we observed basophilic epithelioid cell proliferation suffering abrupt keratinization and presence of eosinophilic bodies called ghost cells (hematoxylin–eosin).

with Dermatology upon the suspicion of a foreign body reaction versus PM, who decided to excise the tumor and send it for pathologic examination. Pathology confirmed the diagnosis of PM (Fig. 1A and B).

The PM is a well-circumscribed benign tumor located in the lower dermis and which extends into the subcutaneous tissue. It consists of irregular islands of epithelial cells, a basophilic stain located in the periphery with scant cytoplasm and hyperchromatic nuclei and other eosinophilic bodies called "ghost or shadow cells" whose nucleus does not stain. The stroma shows a foreign body reaction with giant cells, foci of calcification and ossification.<sup>2</sup> In 2005 there was one case of PM in relation to BCG vaccination.<sup>3</sup> Subsequently, Malpathak et al. described the formation of a giant PM after intramuscular injection. In this case, the authors postulated that local trauma and hematoma development could lead to suppression of apoptosis and thus the formation of the PM.4 Our case shows a clear temporal relationship with the subcutaneous injection of methotrexate, a fact not mentioned in the literature. The trauma caused by puncturing the skin or injecting fluid could act as a trigger factor favoring the development of PM. The increased use of different subcutaneous therapies in IIA should alert physicians treating these patients for the development of PM.

## References

- Turhan-Haktanir N. Pilomatricoma: a review of six pediatric cases with nine lesions. Turkish Journal of Pediatrics. 2009;51:44–8.
- Andrés Andrés AG, Silveira Cancela M, Valdés Tascón F, Lago Mandado P, Abadí Abadí A, Rodicio García M. Pilomatricomas múltiples. Presentación de un caso. Acta Pediatrica Espanola. 2010;68:146–8.
- 3. Aquilina S, Gatt P, Boffa NJ. Pilomatricoma arising al a BCG vaccination site. Clinical and Experimental Dermatology. 2006;31:296–7.
- Malpathak VD, Zawar VP, Chuh AA, Ghadi PS. Giant pilomatricoma following an intramuscular injection. Journal of Dermatological Case Reports. 2008;29:11–3.

Elvira Afonso Pérez, a Carlos Garcia Porrua, b,\* Iria Margarita Castiñeiras Mato, Fernando Bal Nieves<sup>d</sup>

- <sup>a</sup> Medicina Familiar y Comunitaria, Centro de Salud de Guitiriz, Lugo, Spain
- <sup>b</sup> Sección de Reumatología, Hospital Universitario Lucus Augusti, Lugo, Spain
- <sup>c</sup> Sección de Dermatología, Hospital Universitario Lucus Augusti, Lugo, Spain
- <sup>d</sup> Servicio de Anatomía Patológica, Hospital Universitario Lucus Augusti, Lugo, Spain
- \* Corresponding author.

E-mail address: carlos.garcia.porrua@sergas.es (C. Garcia Porrua).