

Reumatología Clínica



www.reumatologiaclinica.org

Images in Clinical Rheumatology

Thoracic spondylodiscitis due to lung-spinal fistula from a cavitating lung injury



Espondilodiscitis torácica secundaria a fístula pulmono-espinal por lesión pulmonar cavitada

Rami Qanneta^{a,b,*}, Graciano García-Pardo^{a,c}

^a Internal Medicine, Hospital Viamed Monegal, Tarragona, Spain

^b Internal Medicine, Hospital Sociosanitari Francolí, GiPSS, Tarragona, Spain

^c Internal Medicine, Hospital Universitari de Tarragona Joan XXIII, Tarragona, Spain

ARTICLE INFO

Article history: Received 21 September 2022 Accepted 2 November 2022

A Caucasian 72-year-old man with chronic obstructive pulmonary disease and paraparesis caused by thoracic spinal cord injury due to traffic accident twenty-five years ago. He presented to the emergency room with one week of cough with purulent sputum, dyspnea with 88 percent of blood oxygen saturation, intermittent fever up to 38 °C and worsening of bilateral lower limbs weakness.

Physical examination was notable for crackles on auscultation in the upper and middle fields of the right lung, as well as spastic paraparesis with normal rectal tone. Blood test showed increased C-reactive protein 15 mg/dL (reference range 0.5–1). Chest X-ray showed right paratracheal infiltrates (Fig. 1A). Chest CT showed cavitating right lung consolidation and crush located at T5-T6 (Fig. 1B). Thoracic spine MRI showed lung-spinal fistula and signs suggestive of spondylodiscitis (Fig. 1C and D).

An empirical antibiotic treatment was initiated with intravenous piperacillin–tazobactam for a presumed bacterial thoracic spondylodiscitis related to contiguous right-side cavitating pneumonia.^{1,2} Microbiological investigations were all negative.

* Corresponding author. *E-mail address:* rqanneta.gipss@gencat.cat (R. Qanneta).

2173-5743/© 2022 Elsevier España, S.L.U. and Sociedad Española de Reumatología y Colegio Mexicano de Reumatología. All rights reserved.

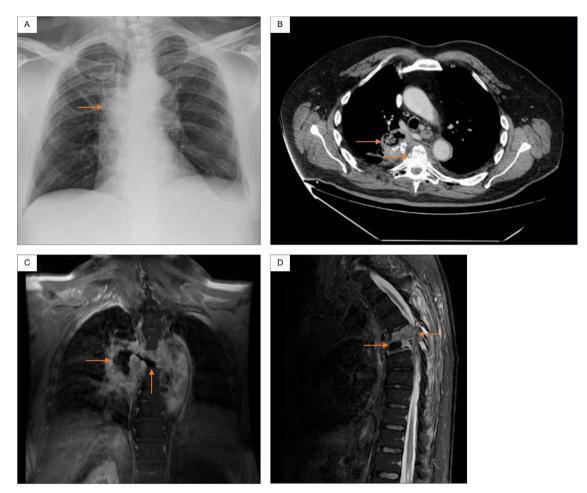

Fig. 1. (A) Chest X-ray: right paratracheal infiltrates. (B) Chest CT: right lung consolidation occupying the azygo-esophageal recess, with aire-fluid level and calcium deposits, as well as a marked crush and destructuring located at the T5-T6. (C) Thoracic spine MRI (coronal): central necrotic-cystic zone occupyping the disc space of the T5-T6 and fistulous communication with the adjacent right lung injury. (D) Thoracic spine MRI (sagittal): diffuse gadolinium enhancement and kyphotic deformity with canal stenosis located at the T5-T6.

To pursue definitive diagnosis, the patient underwent evaluation for percutaneous CT-guided spinal needle biopsy.³ However, he died on the seventh-day hospital stay due to massive hemoptysis and irrecoverable cardiac arrest. The family of the patient refused autopsy.

Conflict of interests

The authors declare they have no conflict of interest.

References

- Oropesa Juanes R, González-Cruz MI, Calvo Catalá J, Campos Fernández C. Espondilodiscitis infecciosa. Reumatol Clin. 2008;4:126–7, http://dx.doi.org/10.1016/S1699-258X(08)71818-7.
- Ferretti GR, Arbib F. Pyogenic spondylodiscitis due to pleurovertebral fistula complicating radiofrequency ablation of pulmonary carcinoma. Diagn Interv Imaging. 2015;96:511–3, http://dx.doi.org/10.1016/j.diii.2014.11.032.
 Fragío Gil JJ, González Mazarío R, Ivorra Cortés J, Cañada Martínez AJ, Salavert
- Fragio Gil JJ, González Mazarío R, Ivorra Cortés J, Cañada Martínez AJ, Salavert Lleti M, Román Ivorra JA. CT-guided needle biopsy in vertebral osteomyelitis: study of factors that could influence in culture yield. Reumatol Clin. 2022;18:20–4, http://dx.doi.org/10.1016/j.reumae.2020.08.007.